

This 31 year-old woman presents with shock and no antecedent medical history.

Why is the patient in shock?



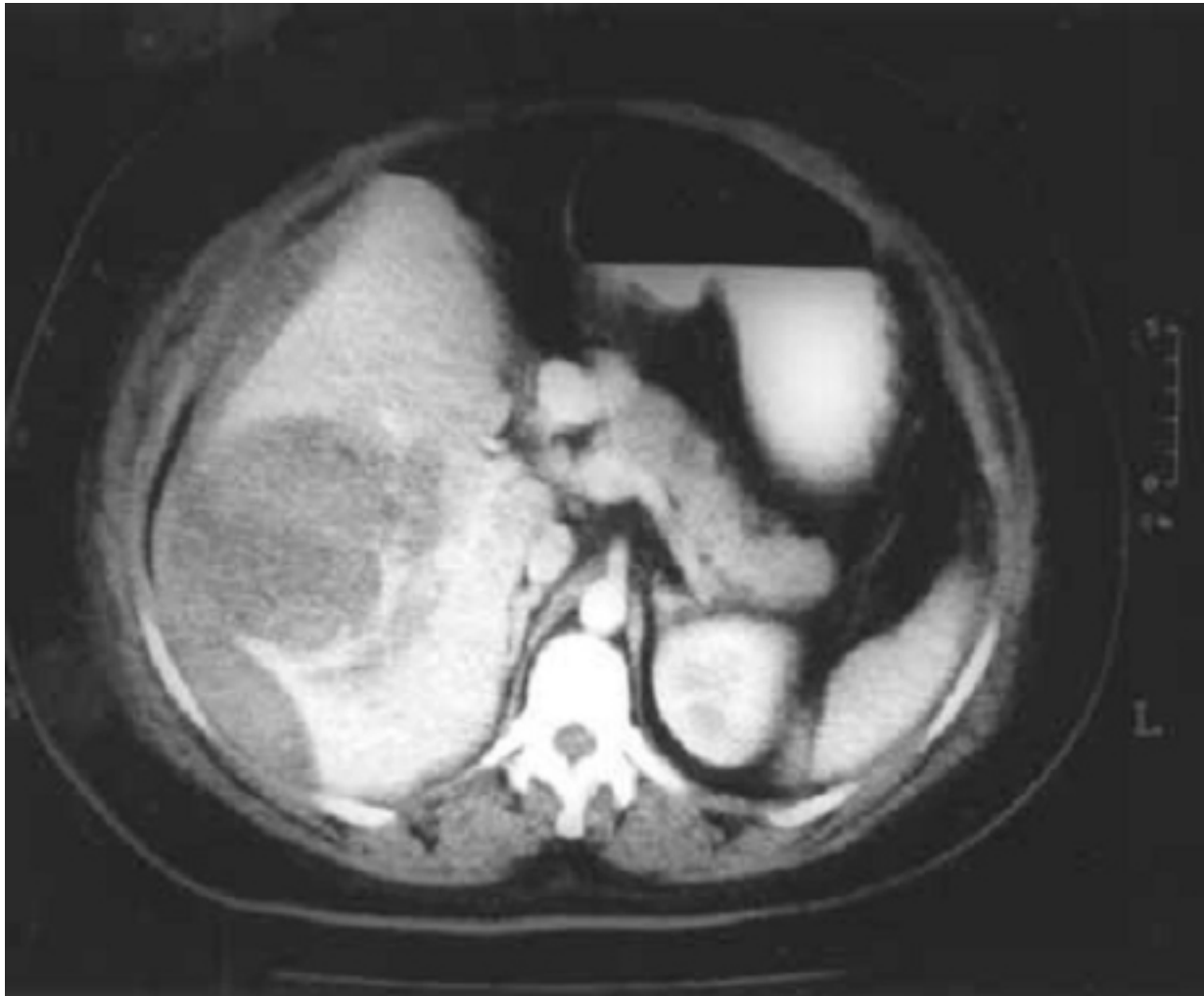

ANSWER: Hemorrhage in a hepatic adenoma.

Explanation: There is evidence of a subcapsular hematoma and hemoperitoneum