

Name this radiologic examination.



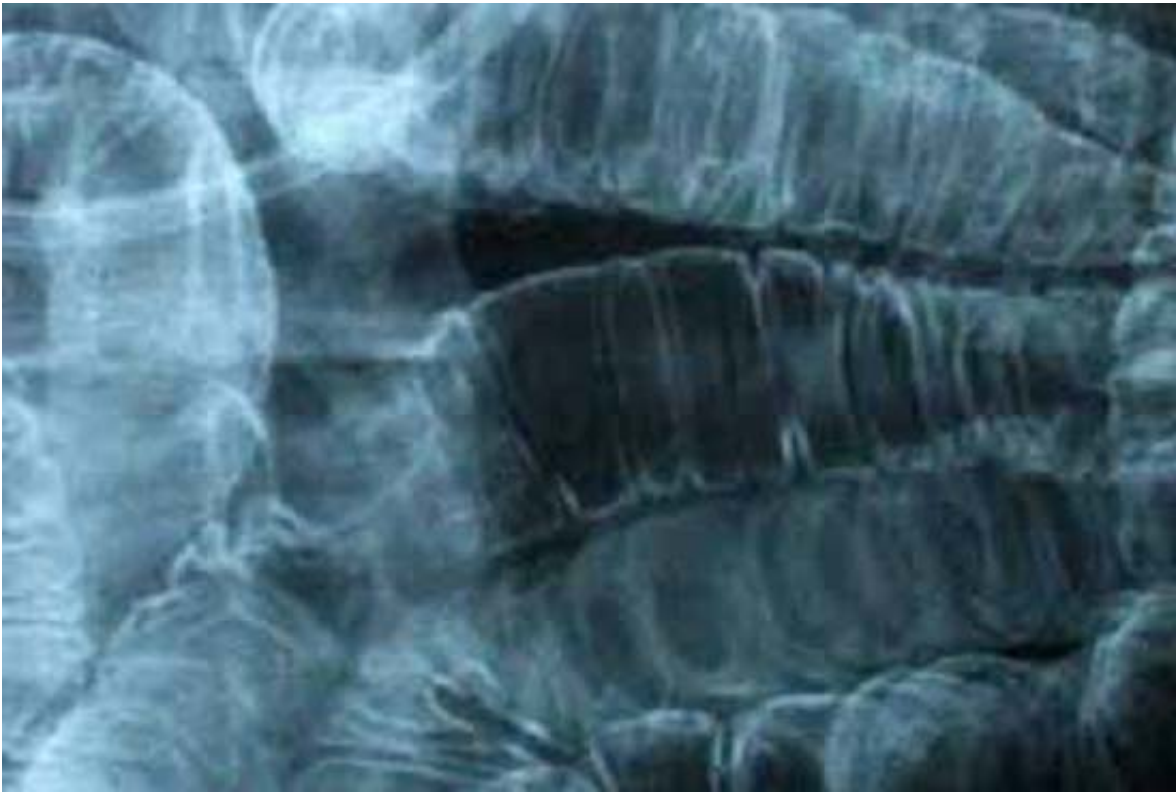

ANSWER: Enteroclysis

Explanation: This is the small bowel in double (or air) contrast. Air can be delivered by nasal tube or evanescent tablets.