

What is this frond-like structure seen on M2A small bowel endoscopy?



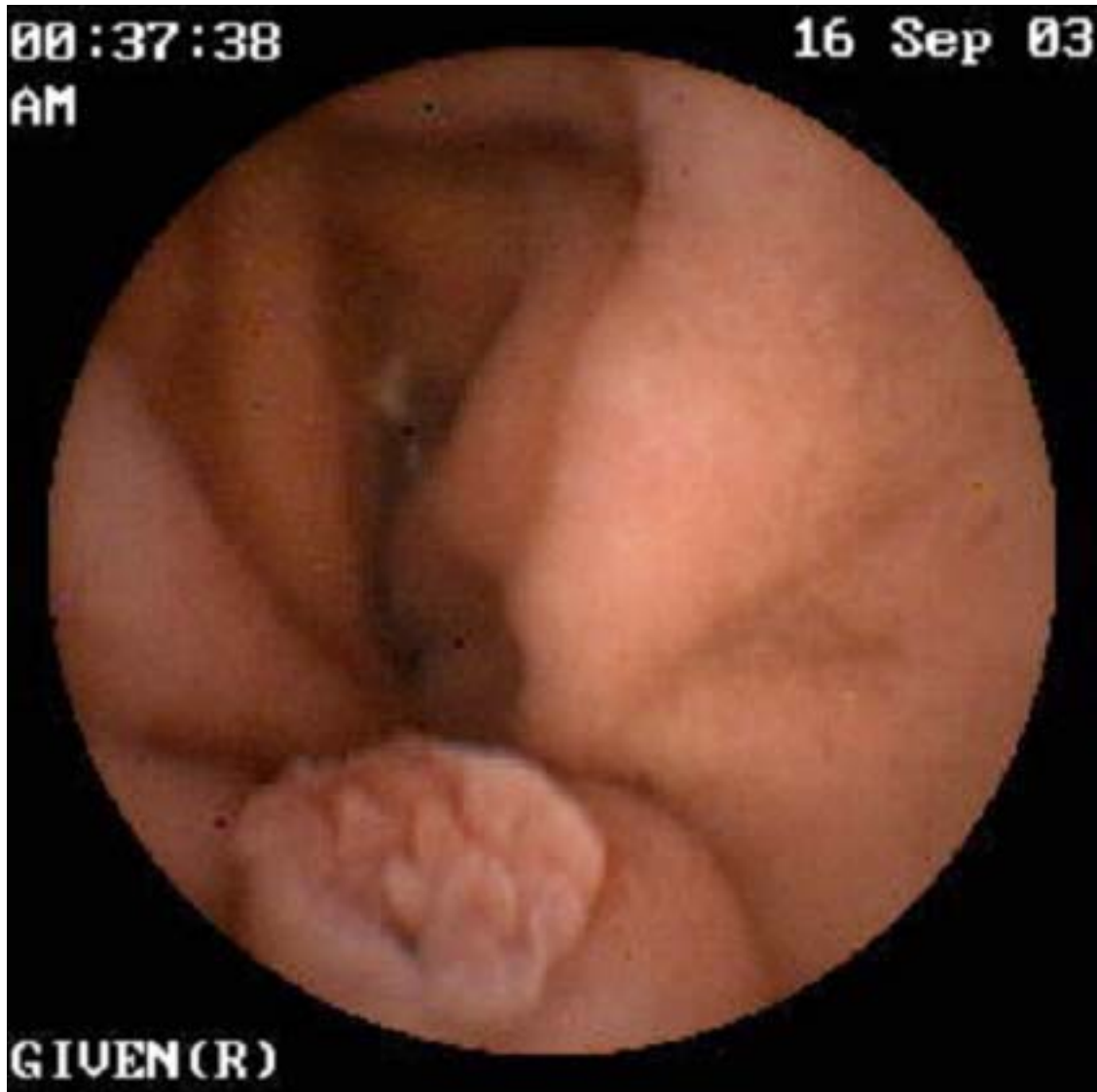

**ANSWER:** *Normal papilla*