

This condition commonly complicates severe ulcerative colitis of long duration.



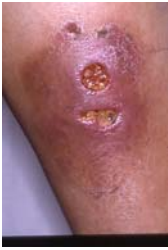

ANSWER: pyoderma gangrenosum.

PG can be seen in ulcerative colitis or Crohn's but most commonly is seen in pancolitis of long term duration.