

A 29 year-old male from Central America has eosinophilia, occult bleeding, and iron deficiency anemia but no weight loss, chronic diarrhea, or gross GI bleeding. Stool examination for ova and parasites reveals the eggs shown below.

What is this parasite?



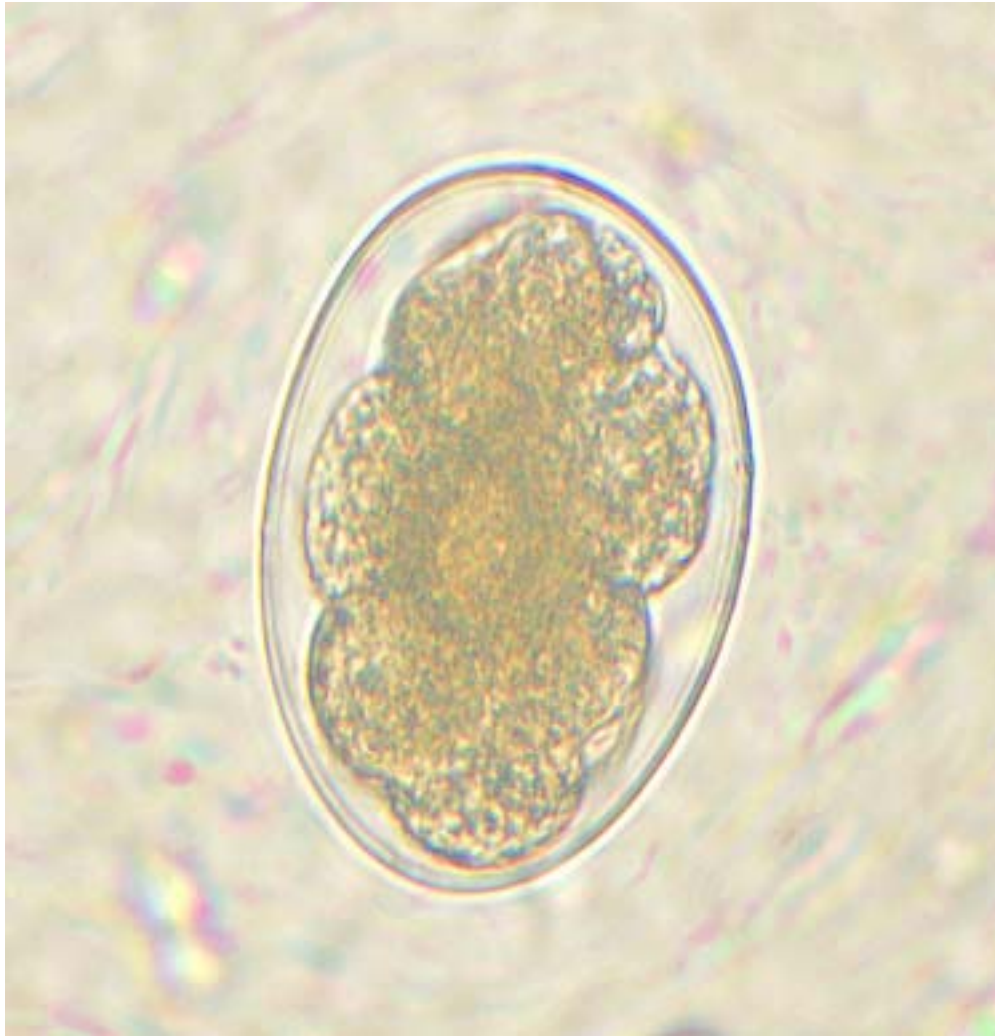

ANSWER: *Necator americanus*