

Synovitis with effusion, migratory, often monoarticular is associated with what GI condition?



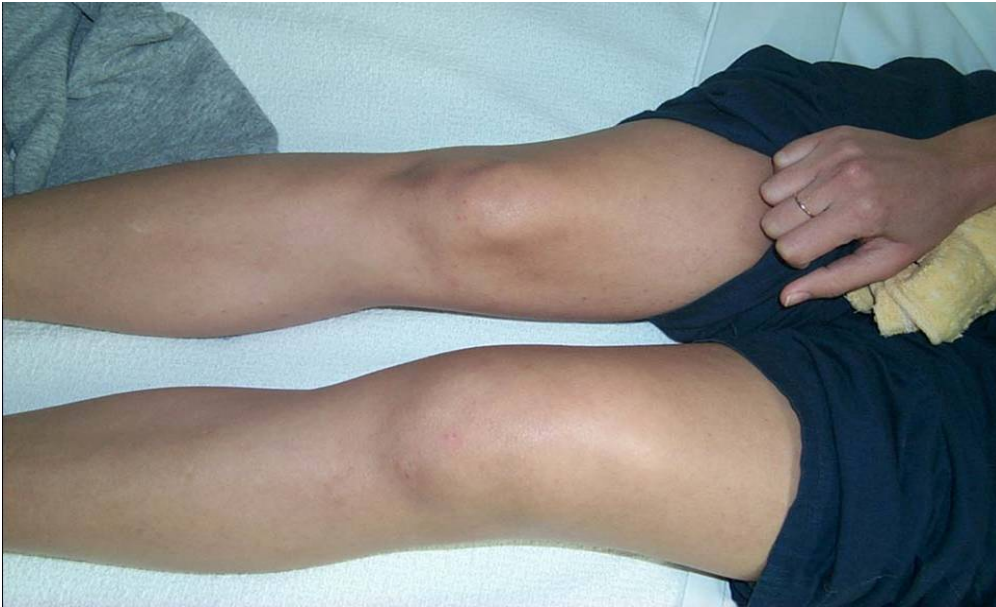

ANSWER: Inflammatory Bowel Disease

Picture depicts inflamed swollen knee joint in patient with IBD. Other answer acceptable would include ulcerative colitis, Crohn's Disease, Regional enteritis.